



Dr. Zavattero Emanuele

Patient: Gozzi Alberto

Date of Scans: 15/05/2025

Date of Surgery: -

Rendering

Case ID: 25AA01

Version: V4

Pr.0010 19_05_25

Pre

Gozzi Alberto: 25AA01



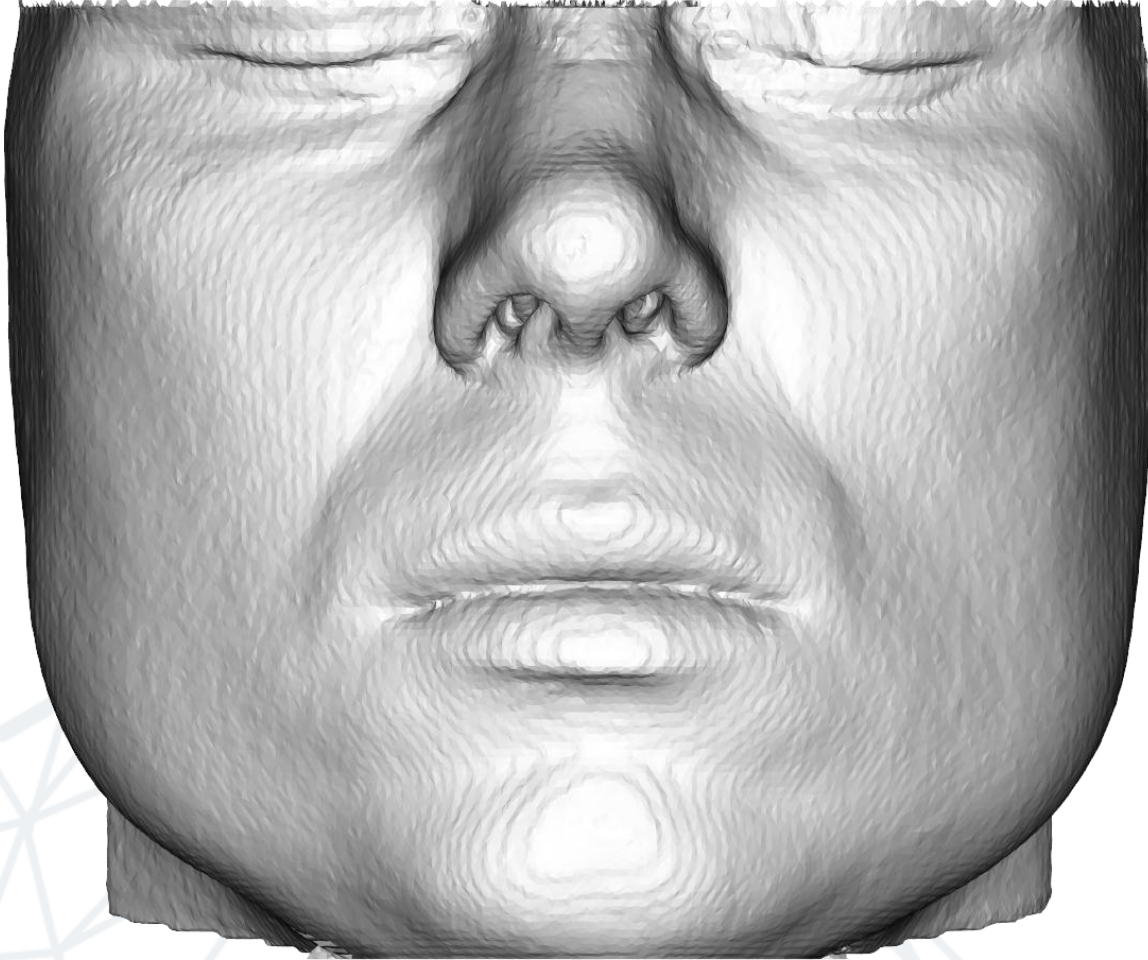

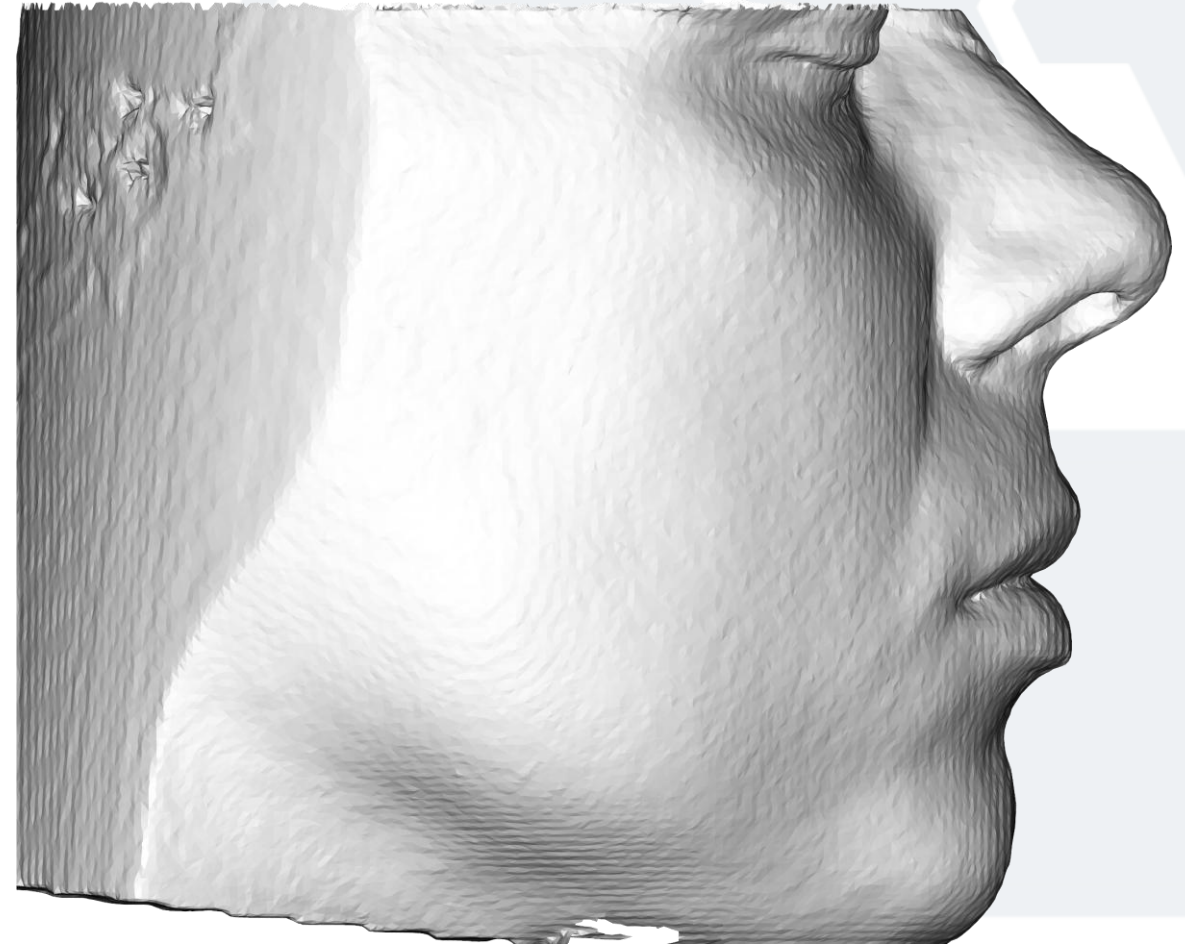

Pre



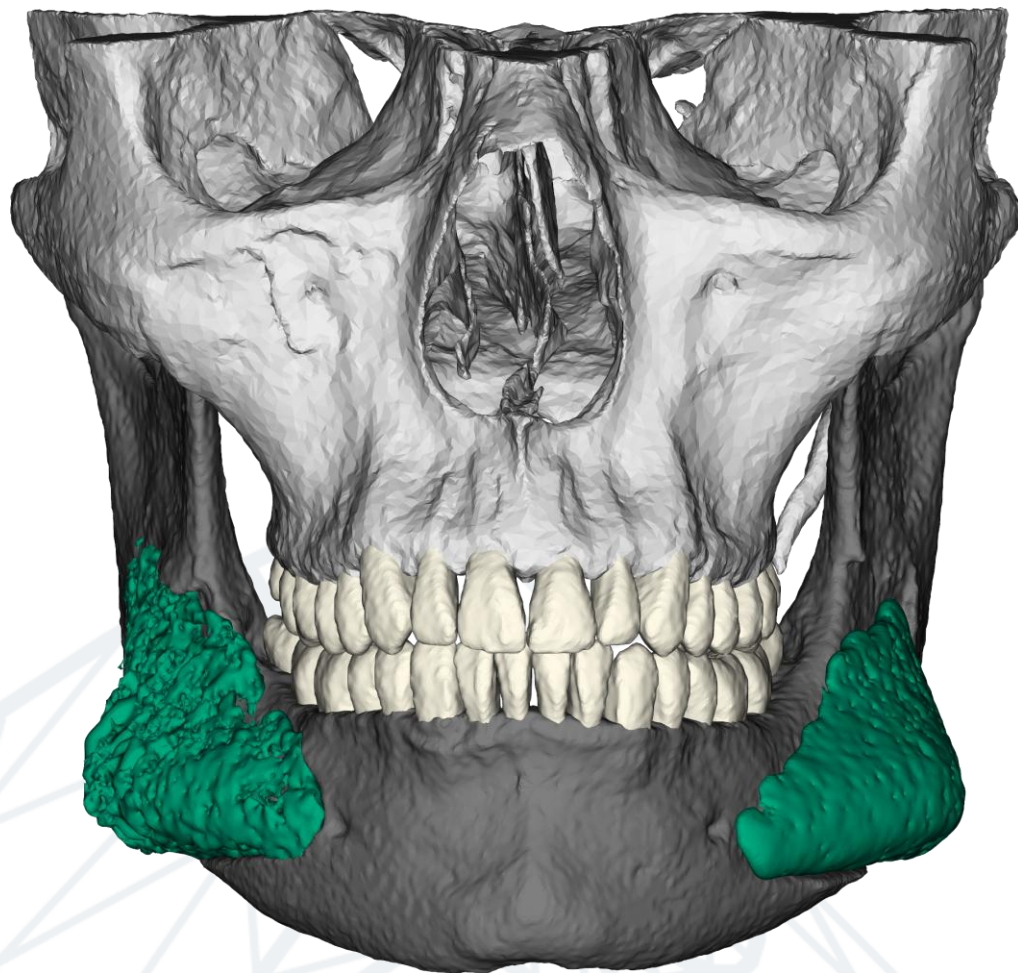

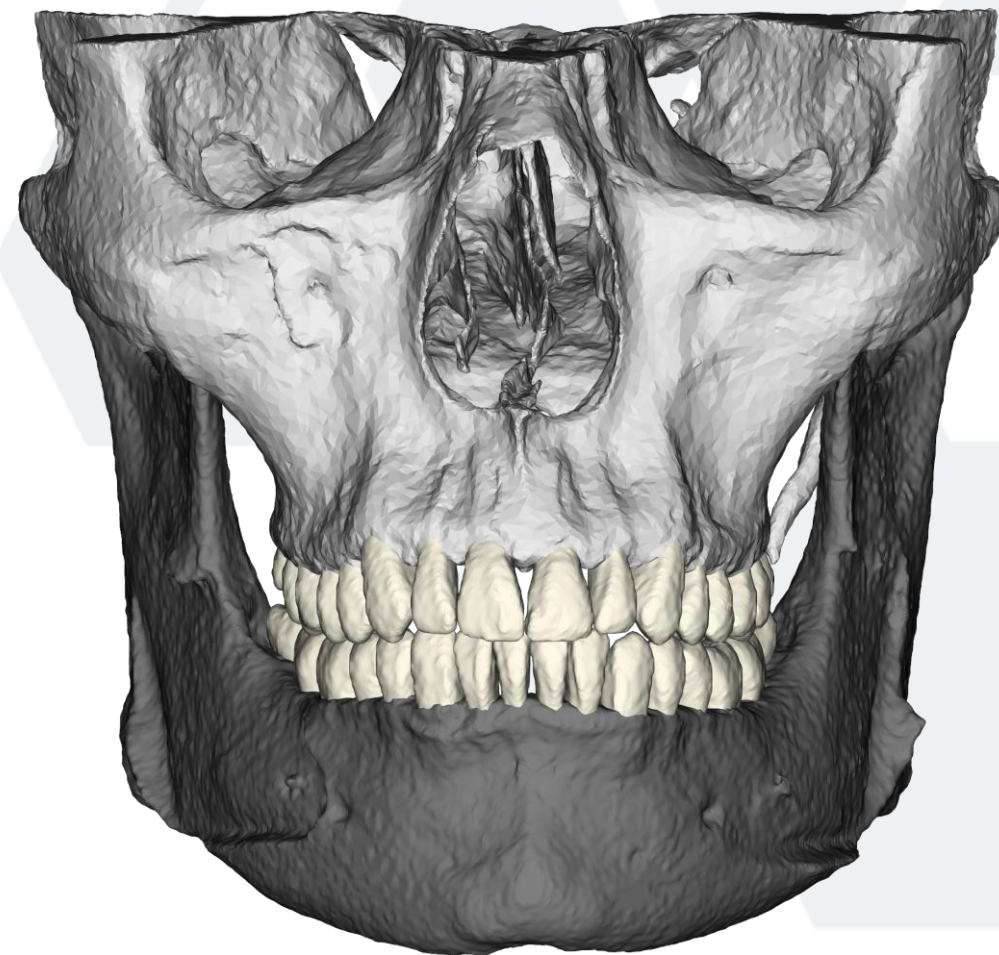

Pre



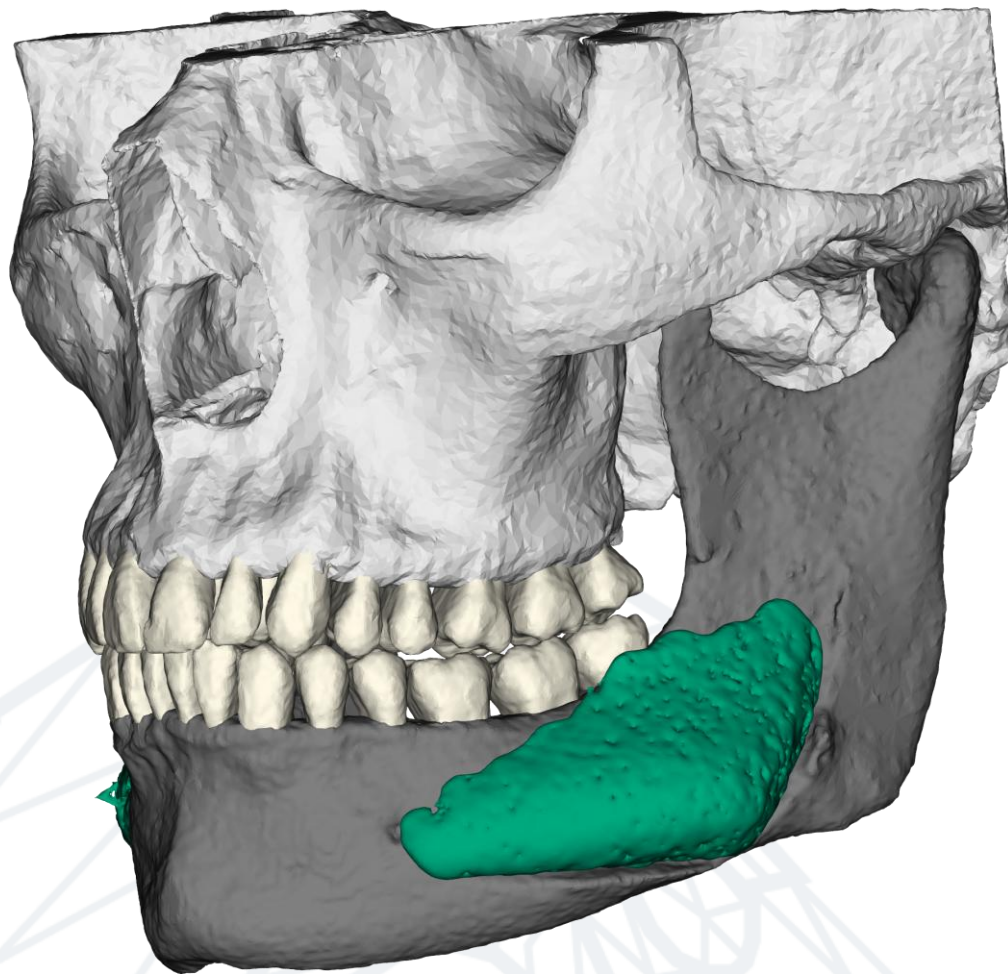

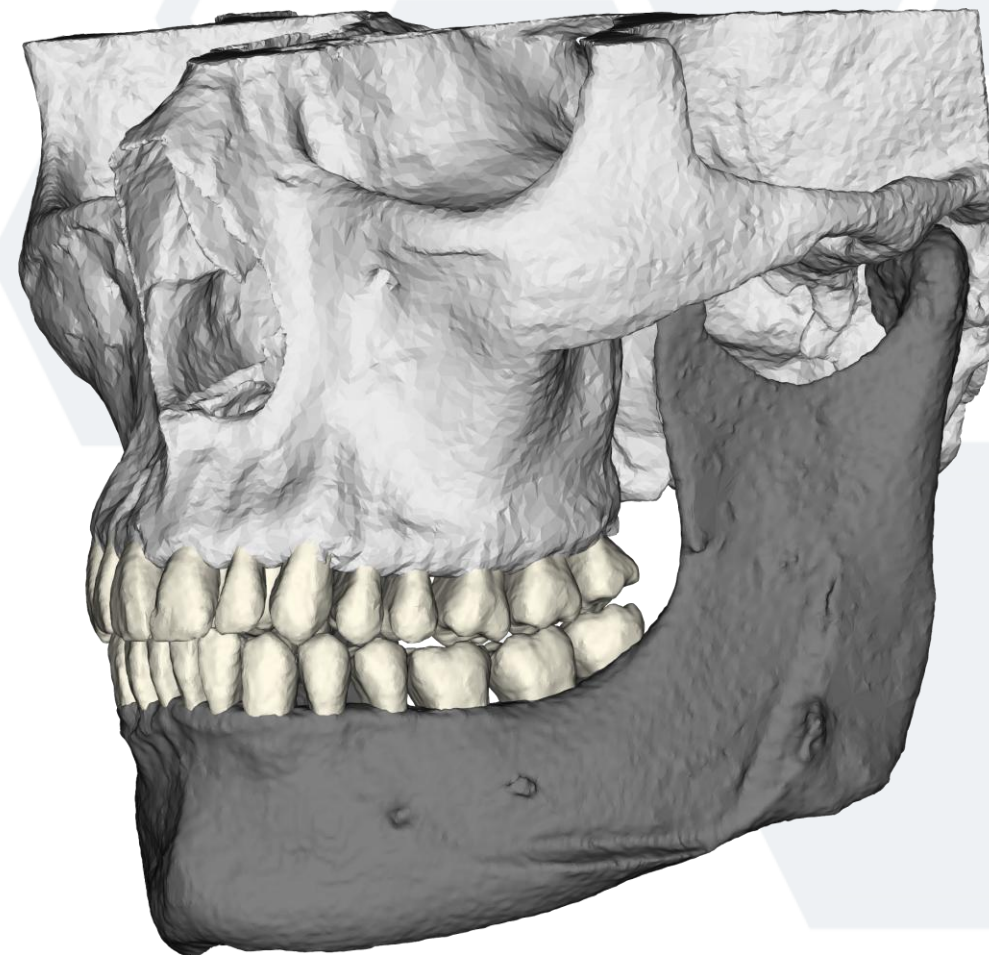

Pre

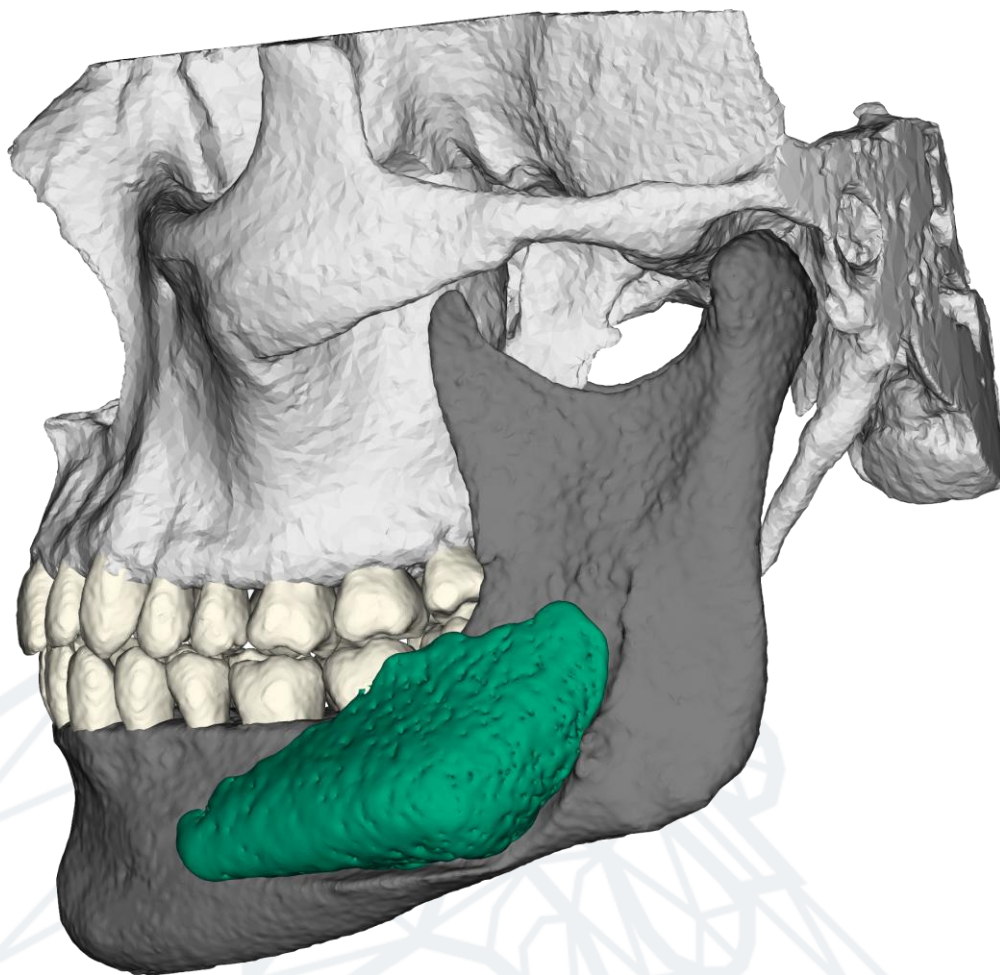

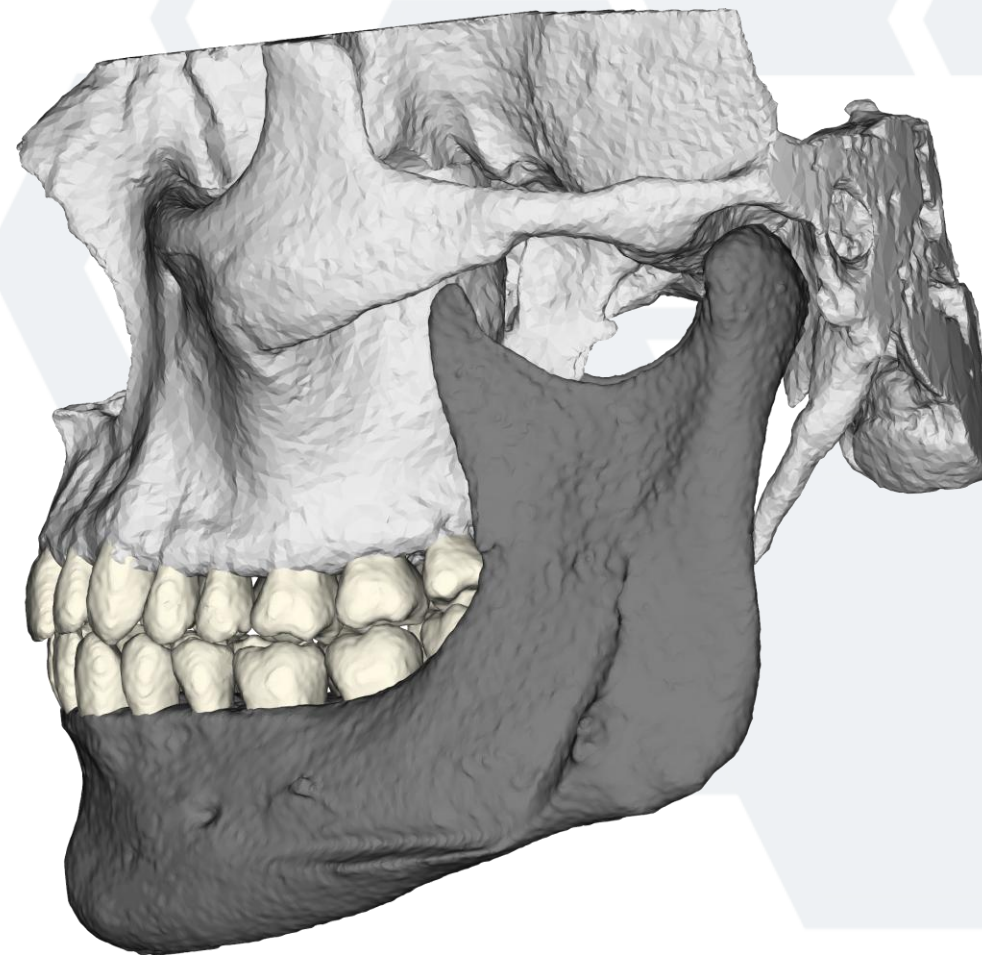

Pre

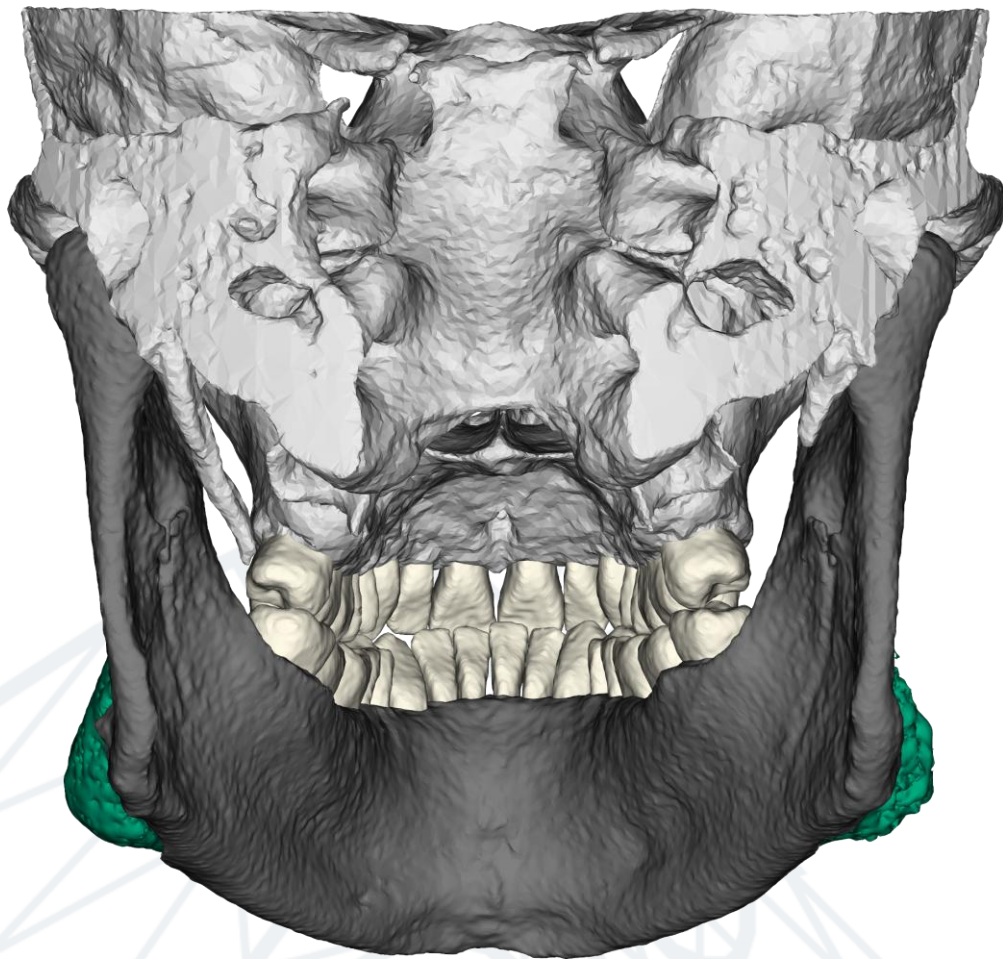

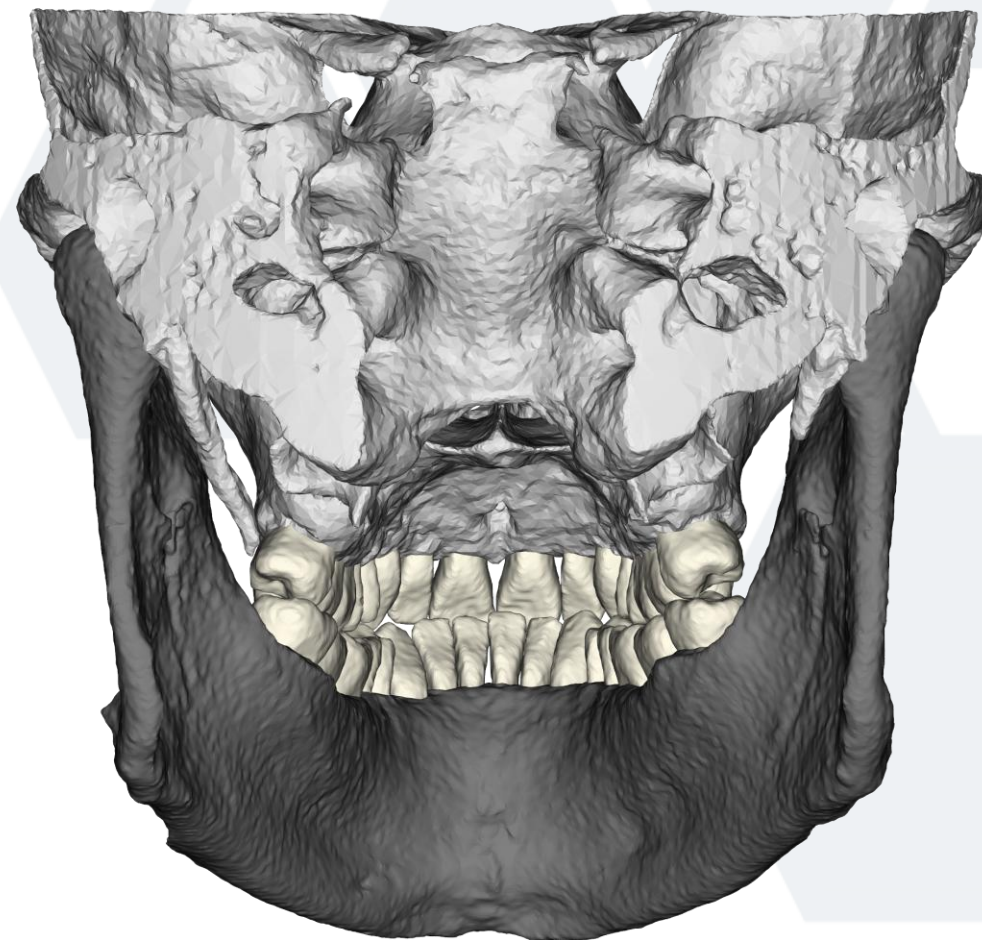

Pre

Gozzi Alberto: 25AA01

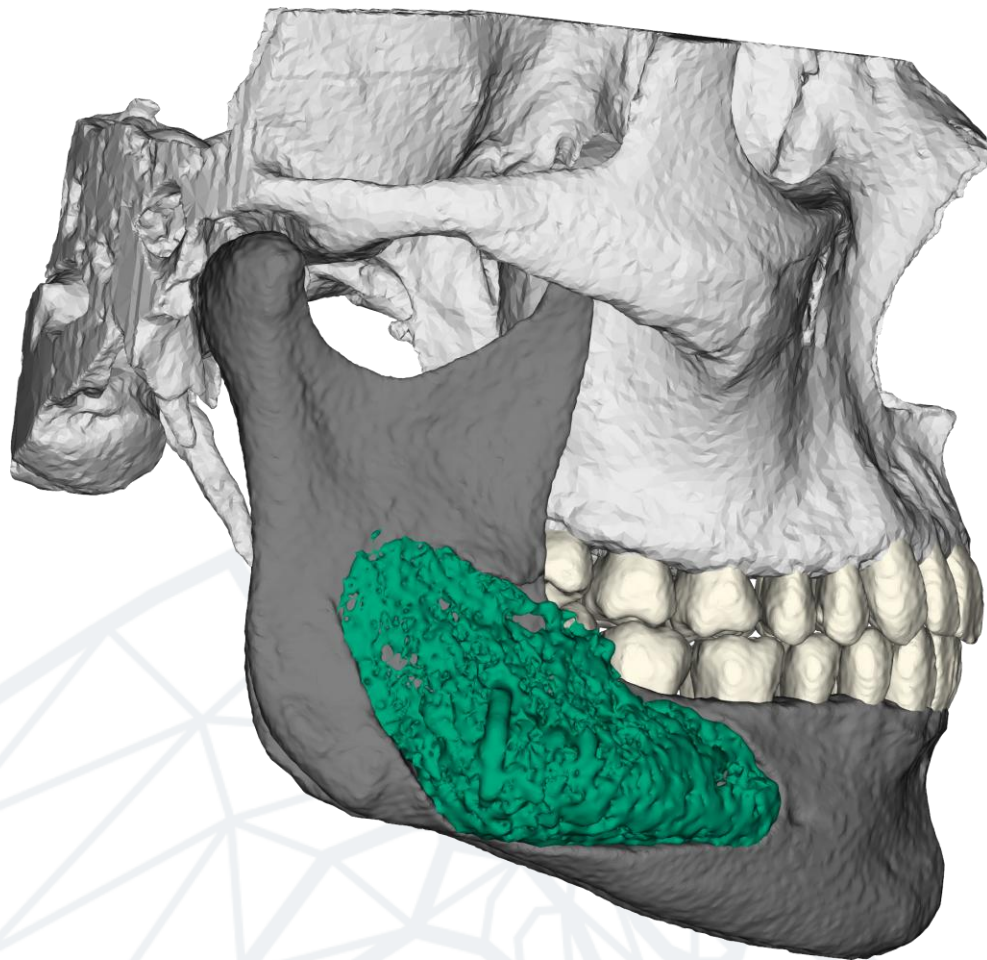

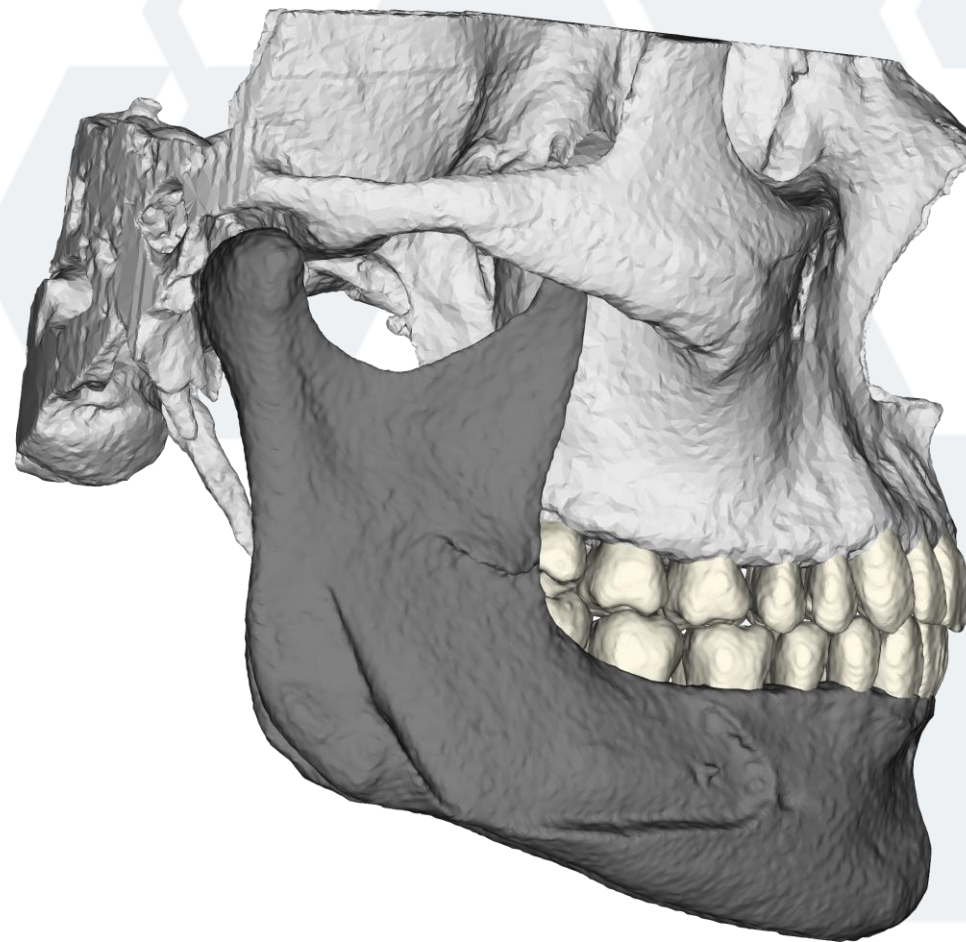

Pre



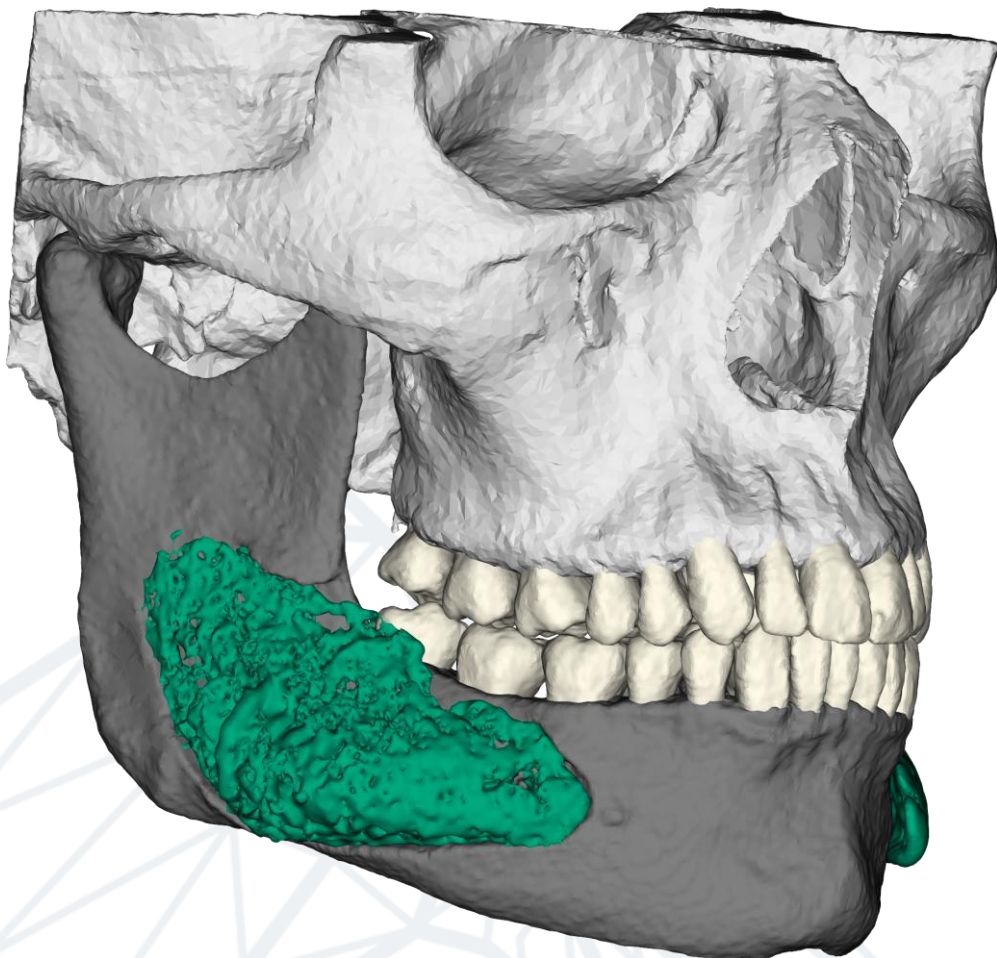

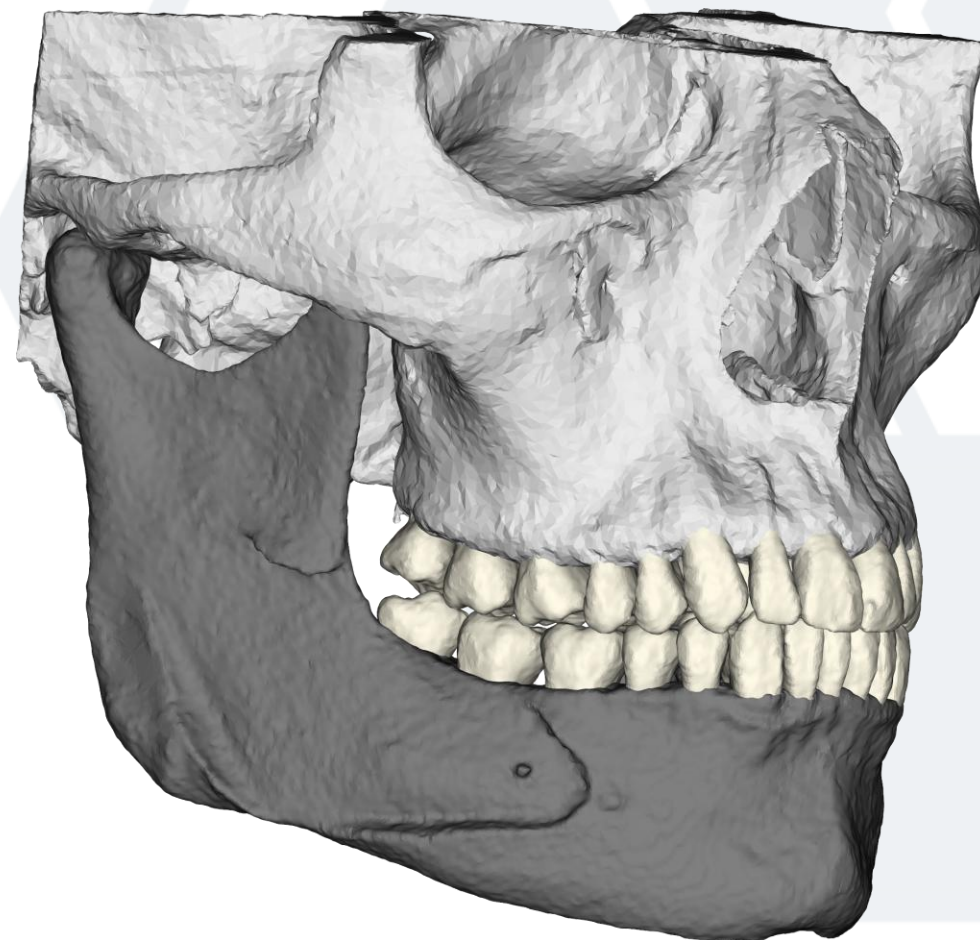

Pre

Gozzi Alberto: 25AA01



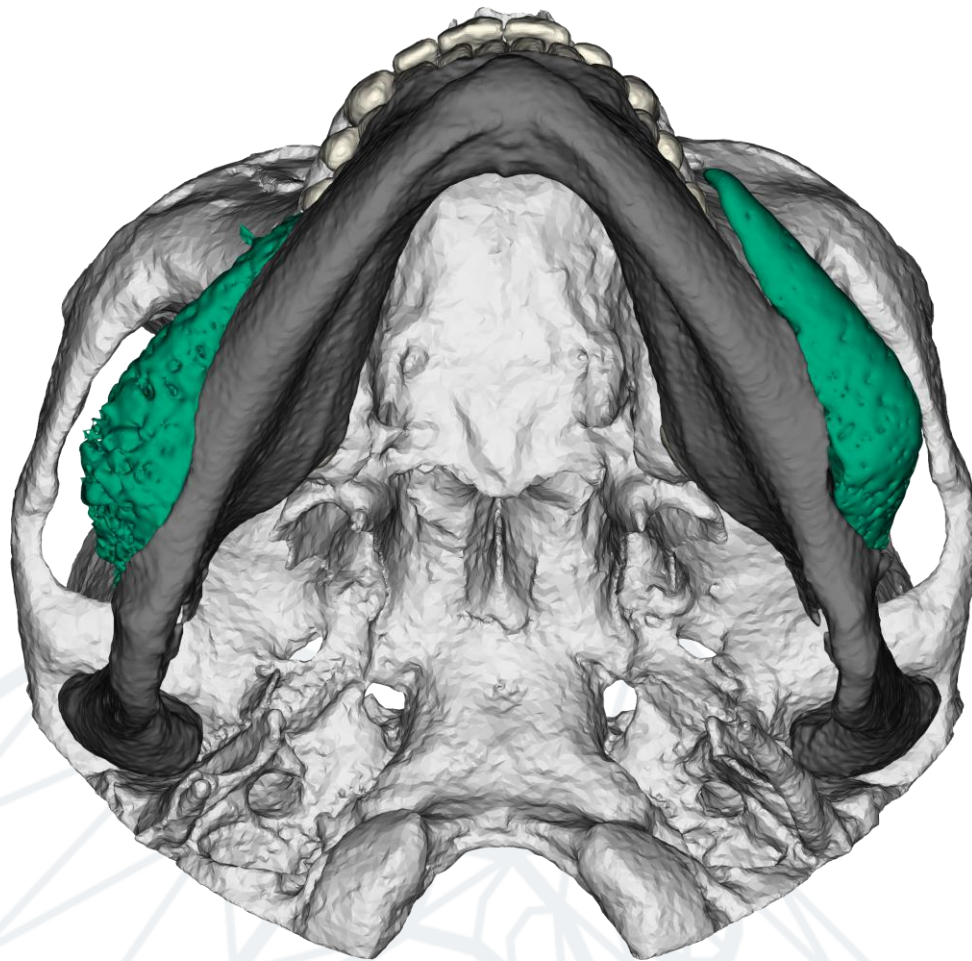

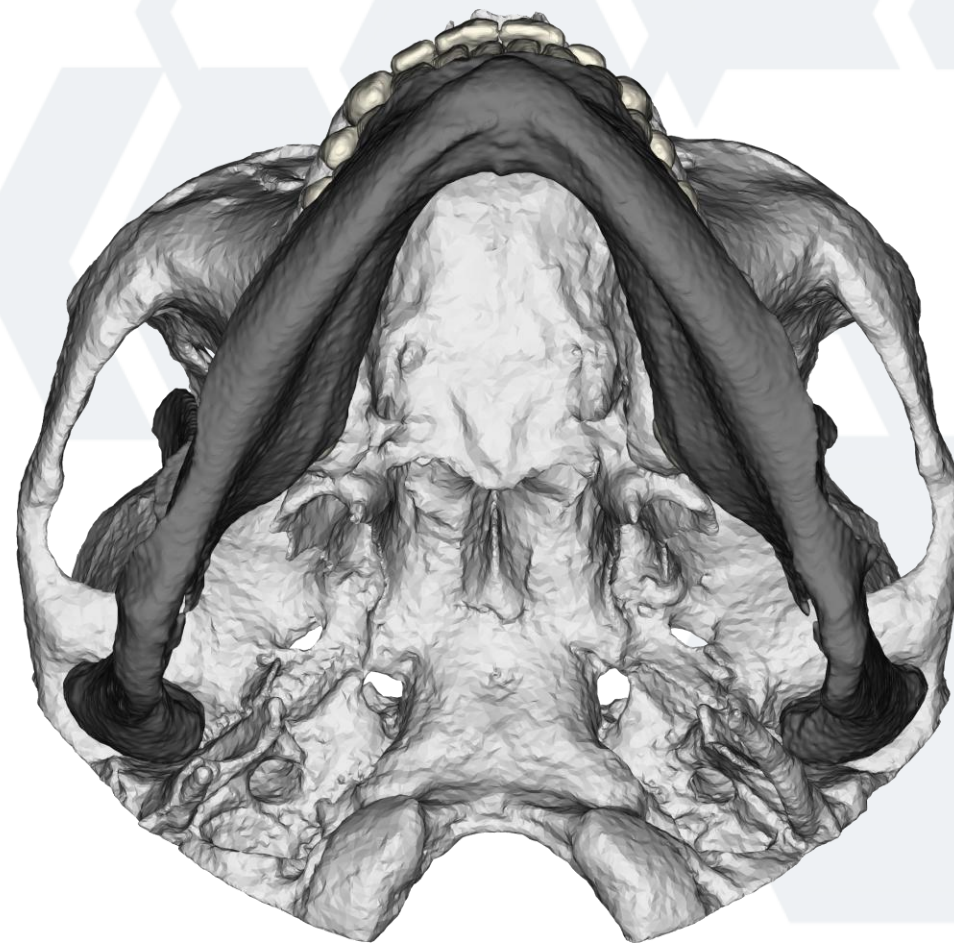

Planning

Gozzi Alberto: 25AA01



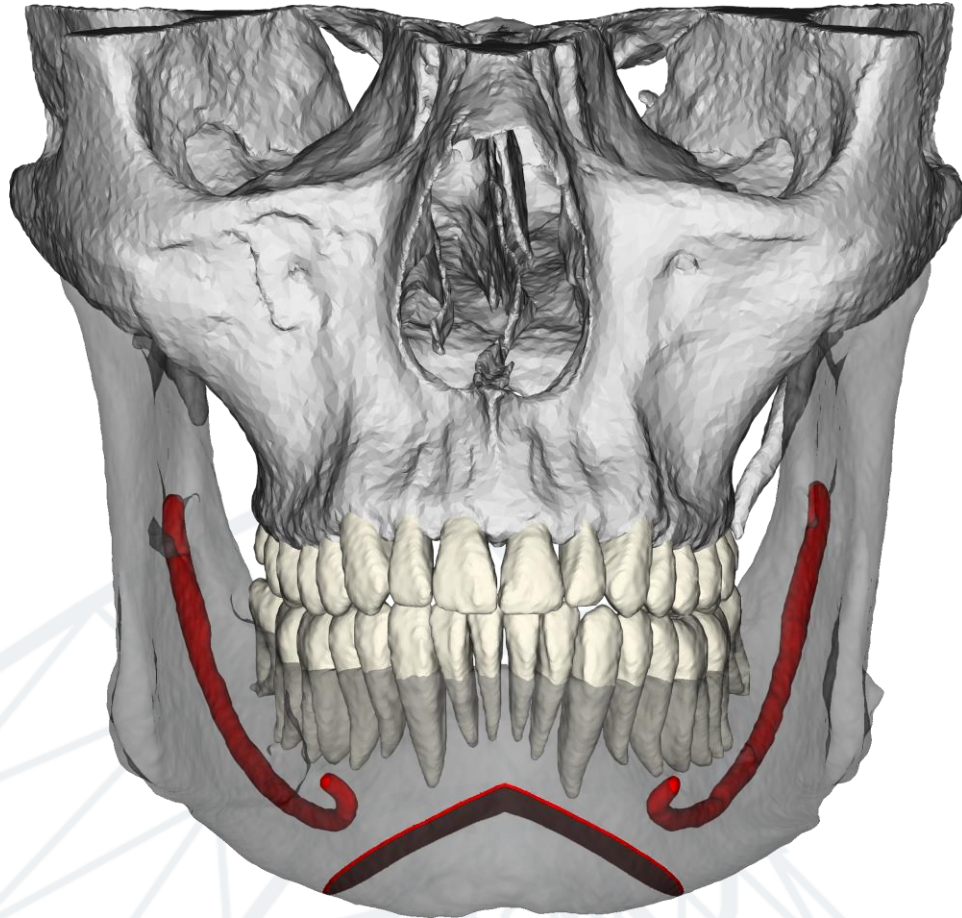

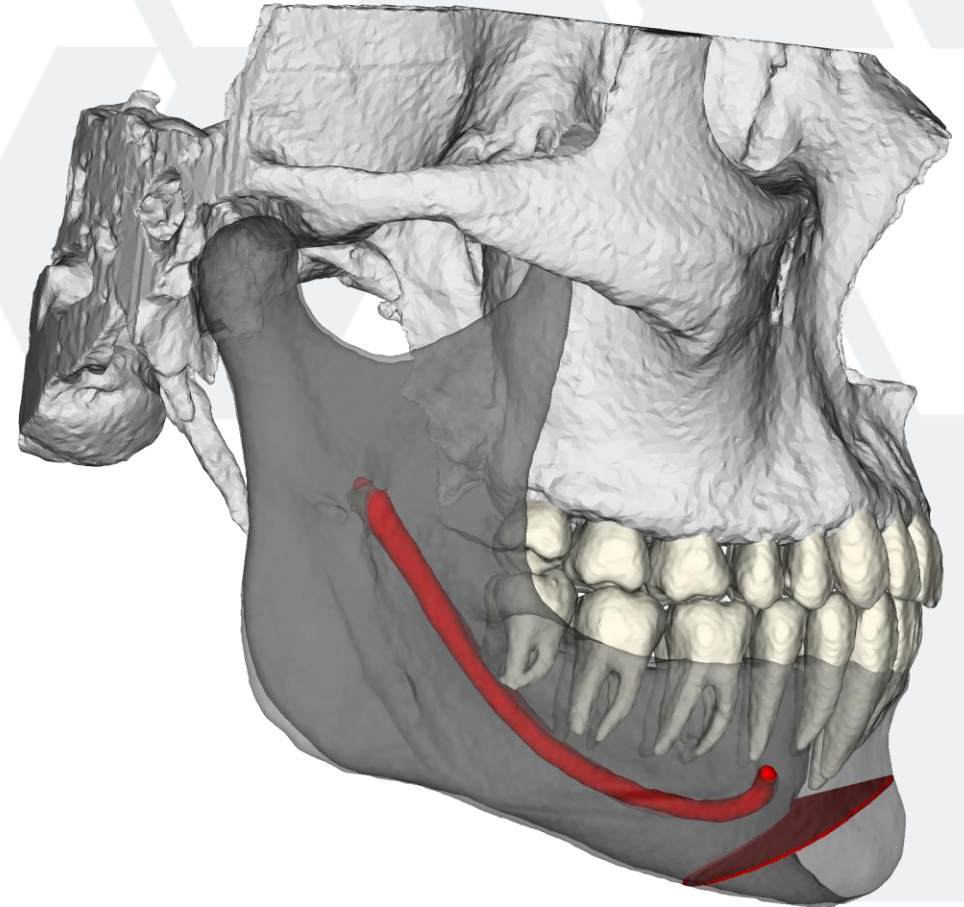

Planning

Gozzi Alberto: 25AA01



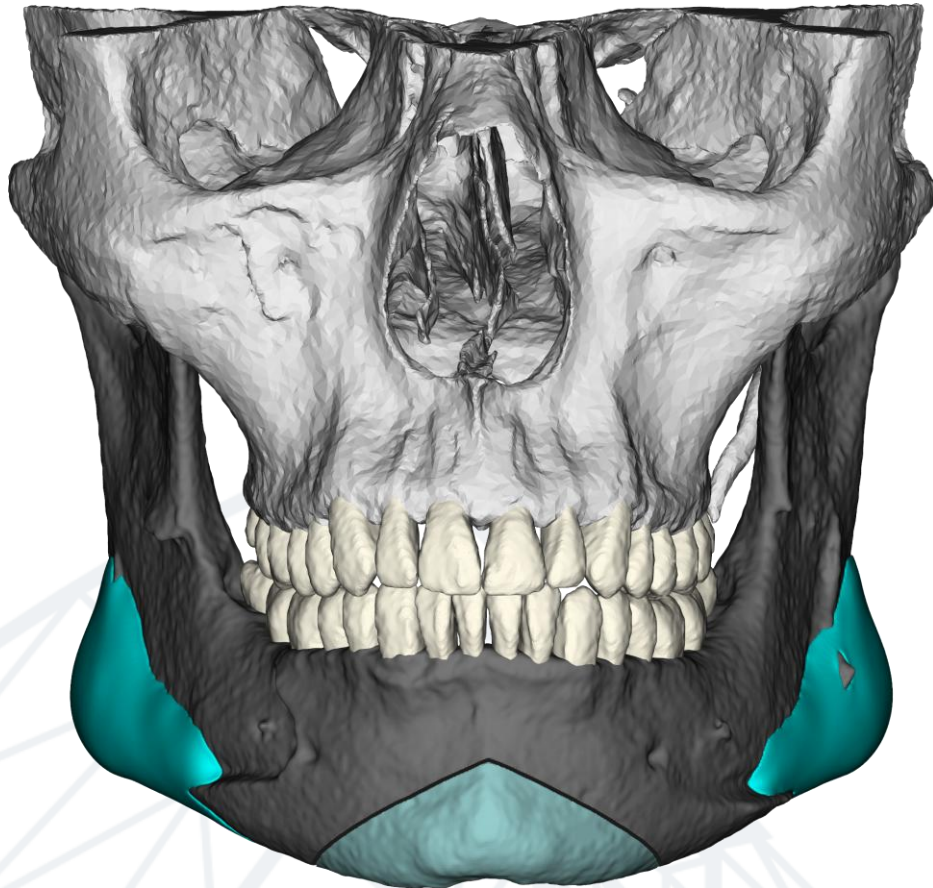

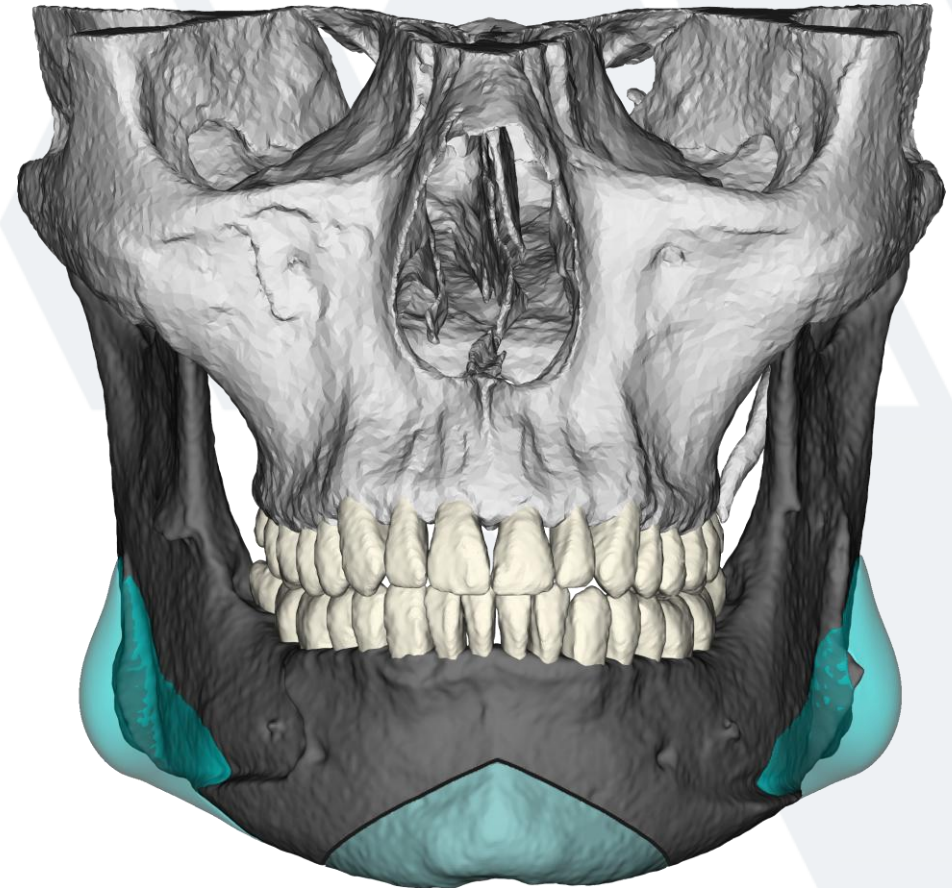

Planning

Gozzi Alberto: 25AA01



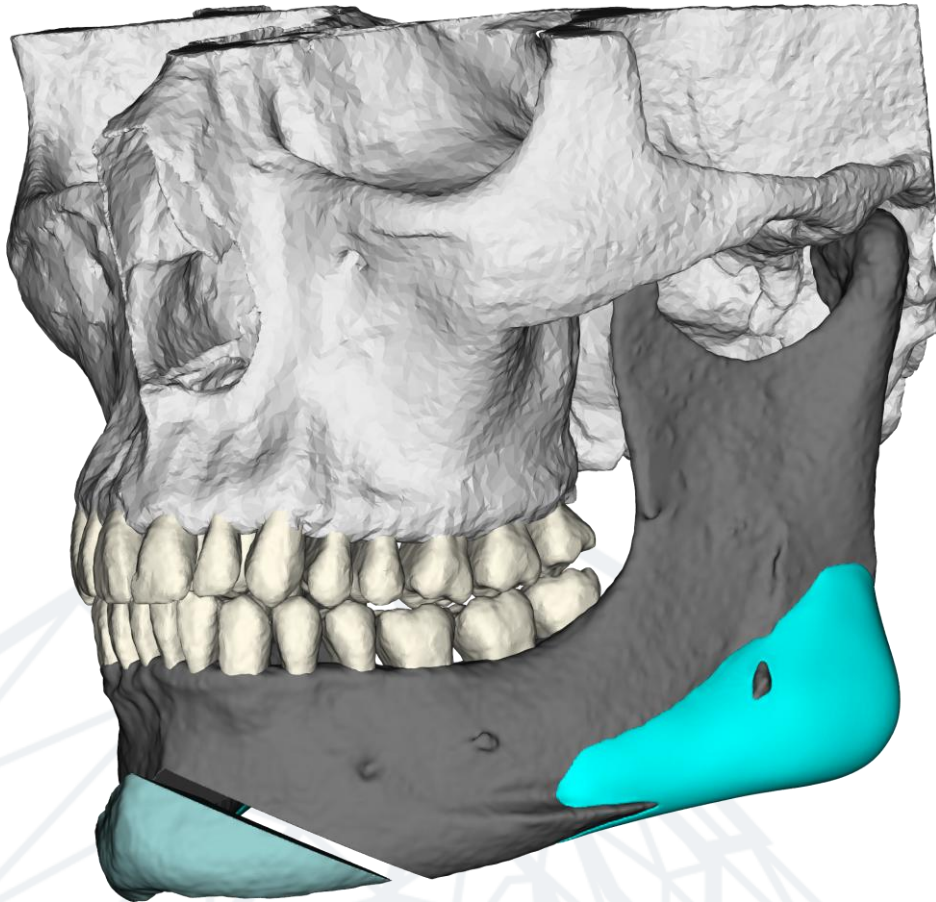

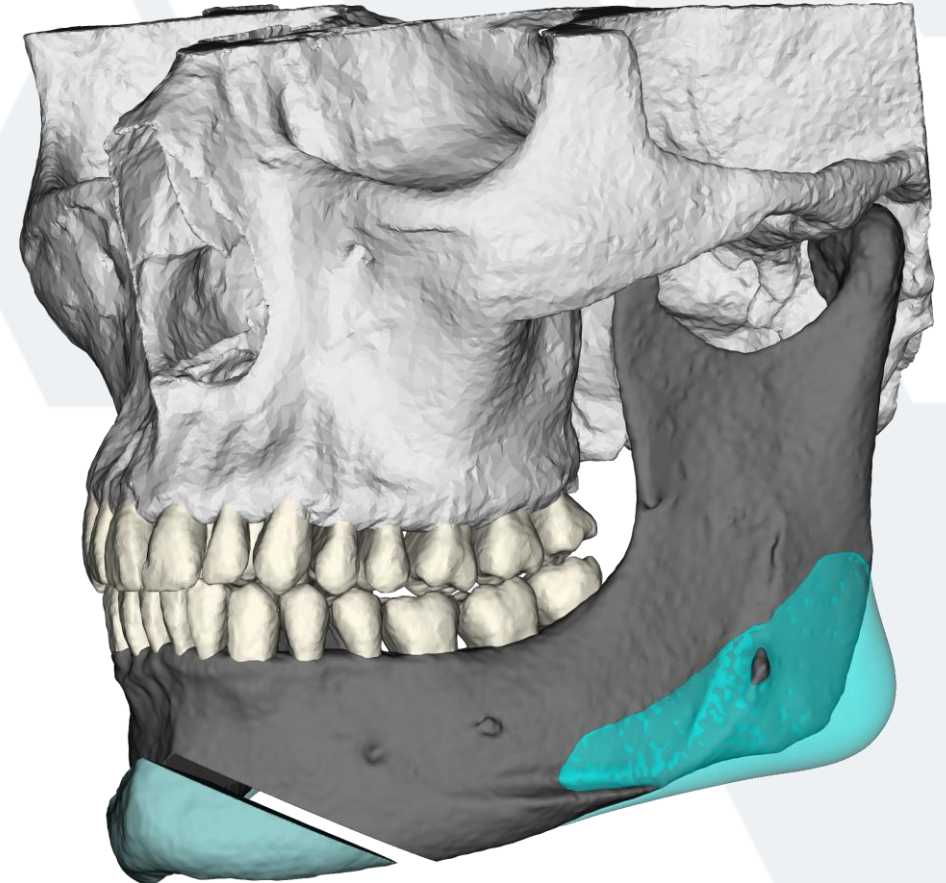

Planning

Gozzi Alberto: 25AA01



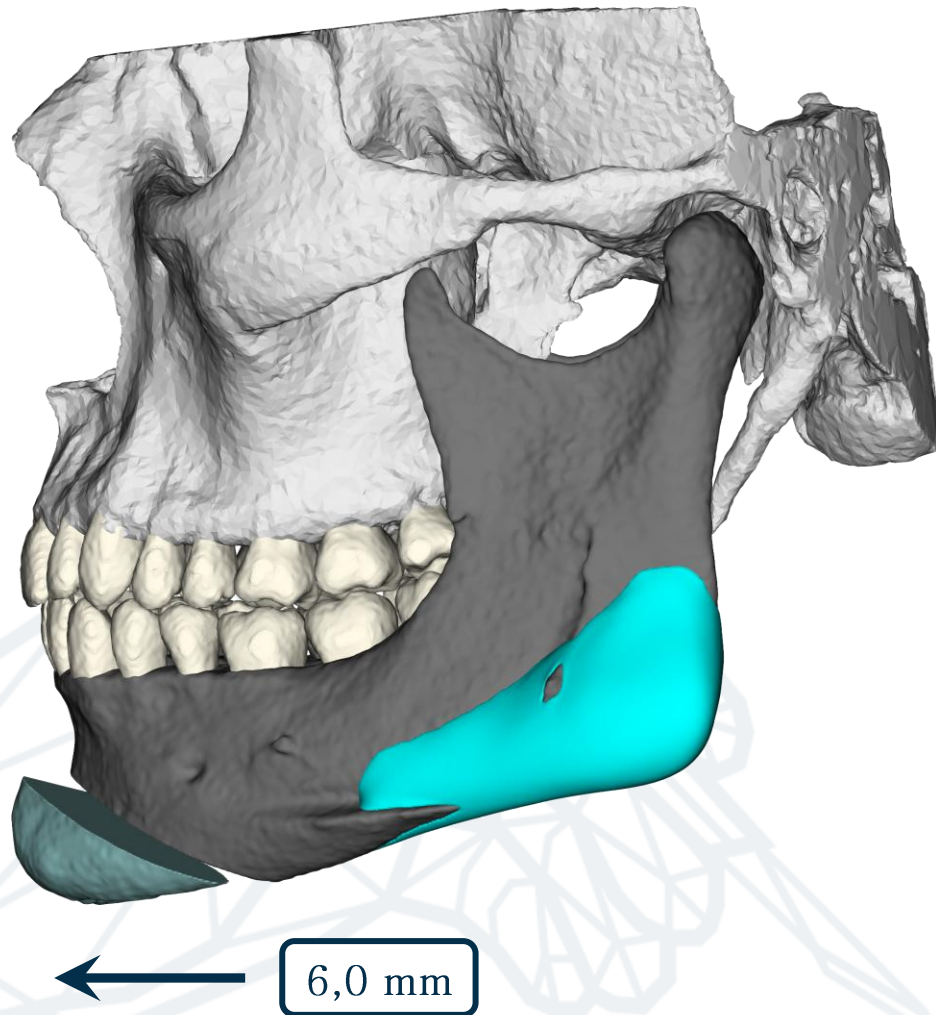

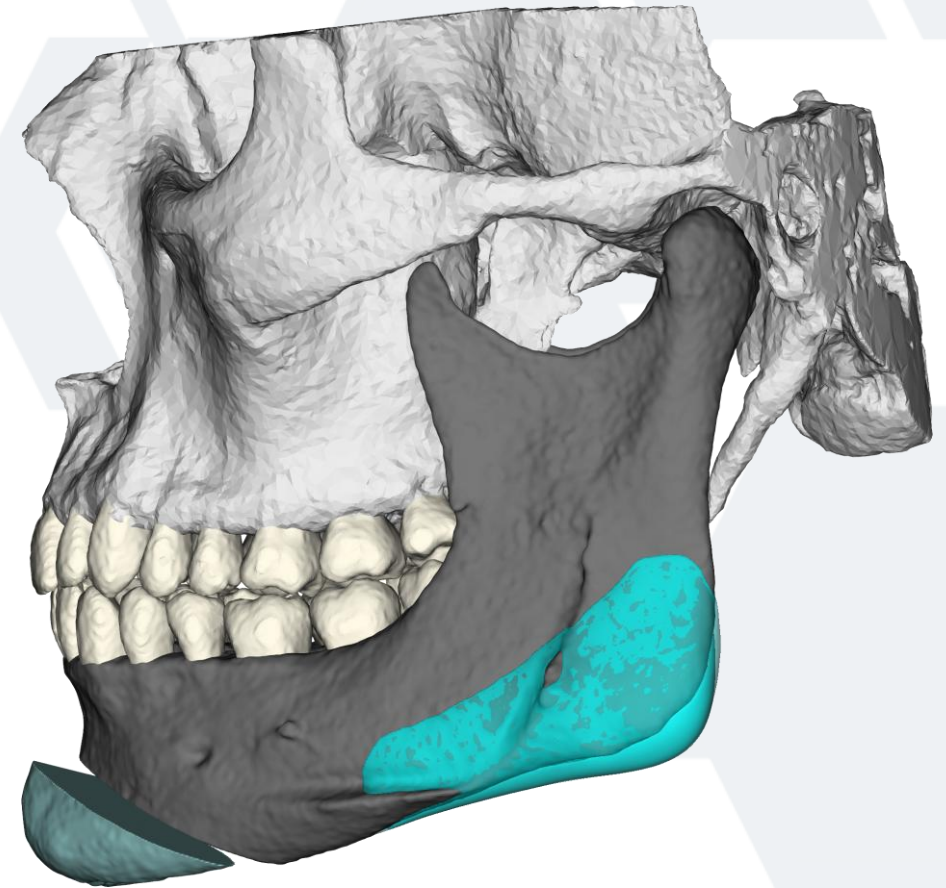

Planning

Gozzi Alberto: 25AA01



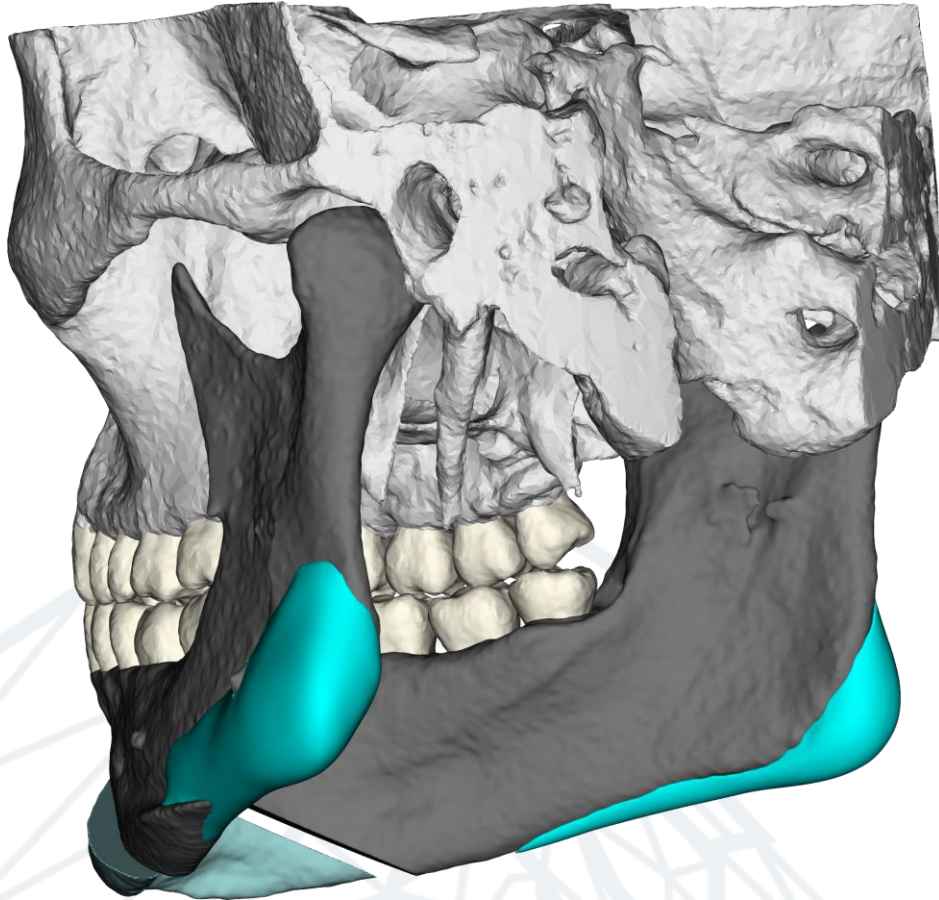

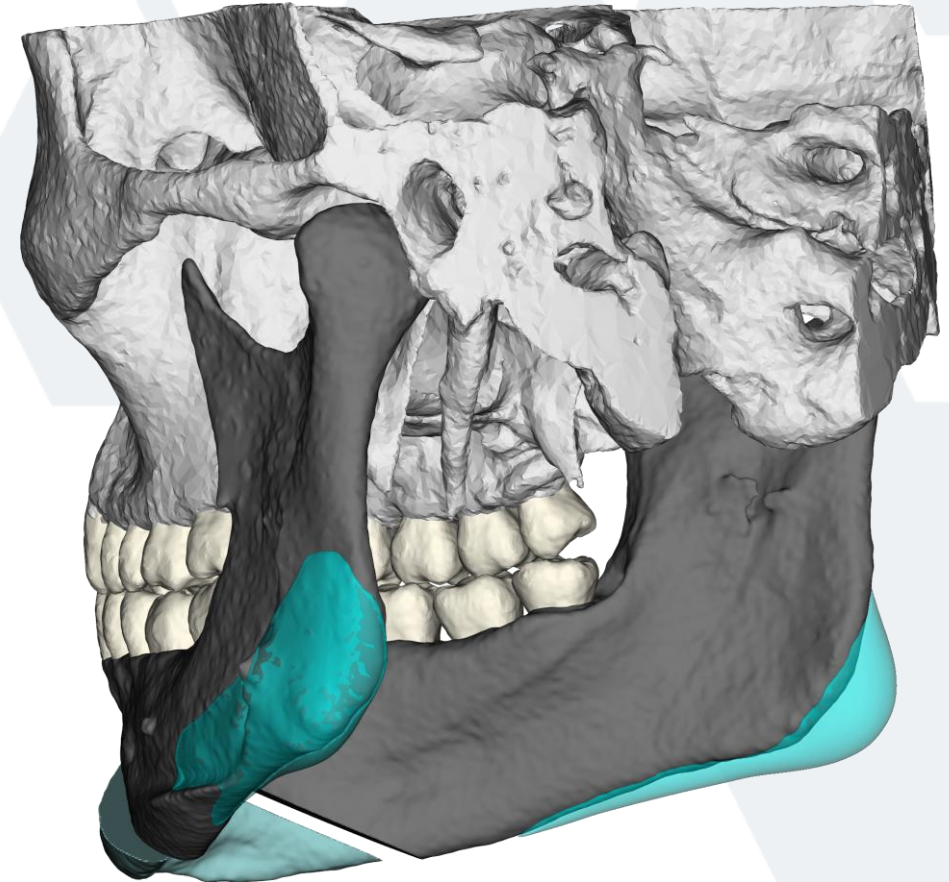

Planning

Gozzi Alberto: 25AA01



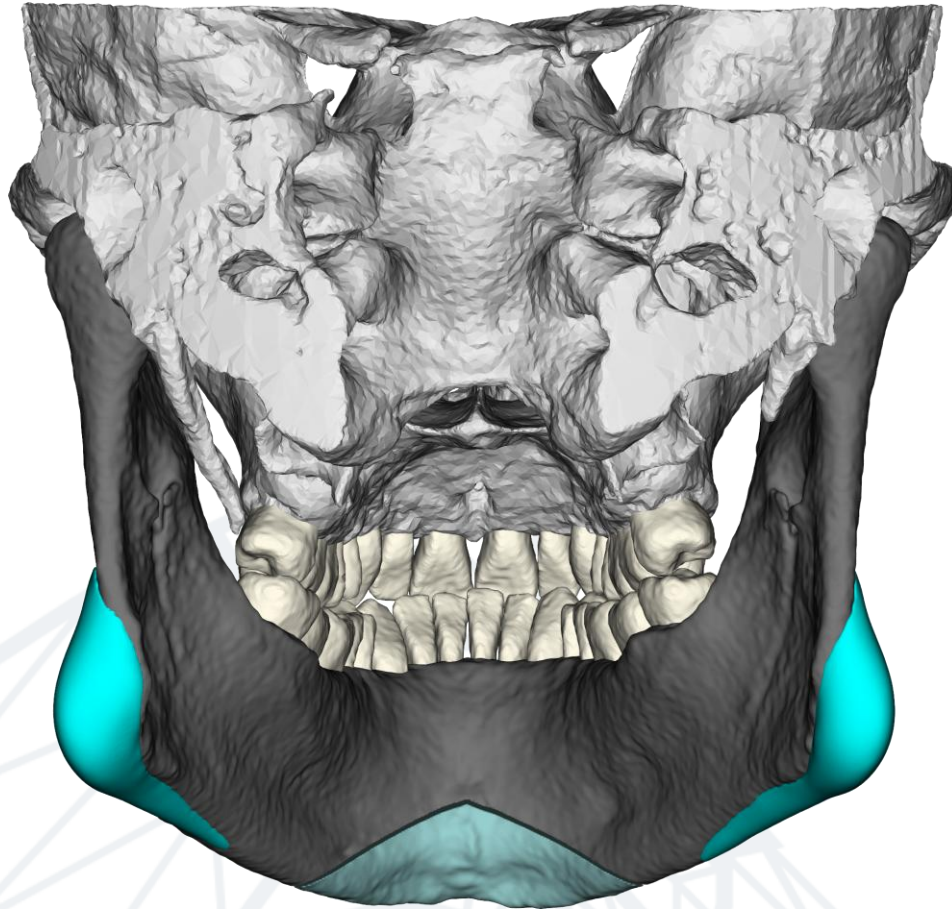

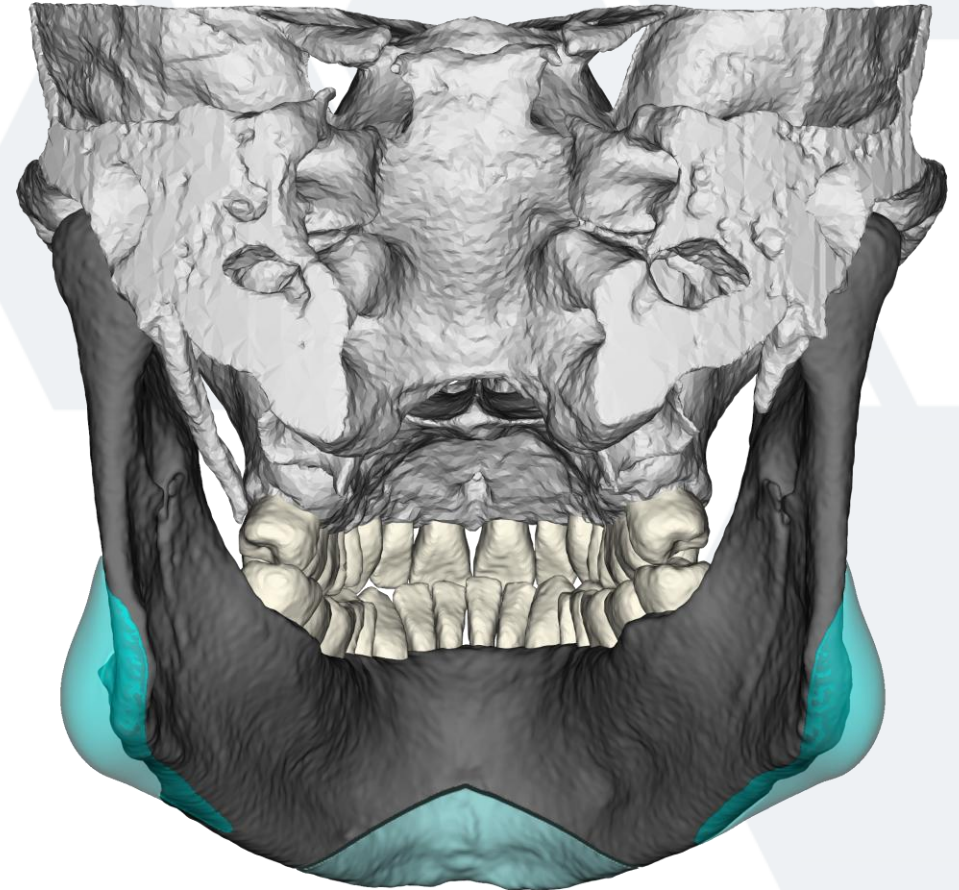

Planning

Gozzi Alberto: 25AA01

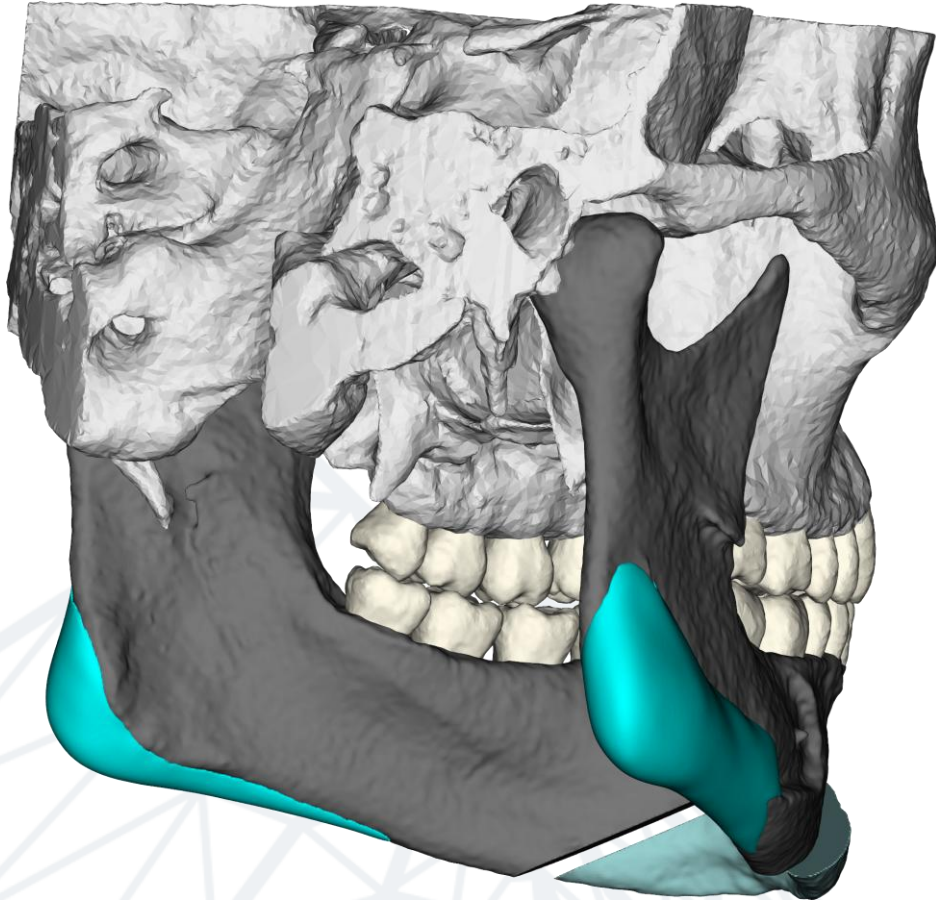

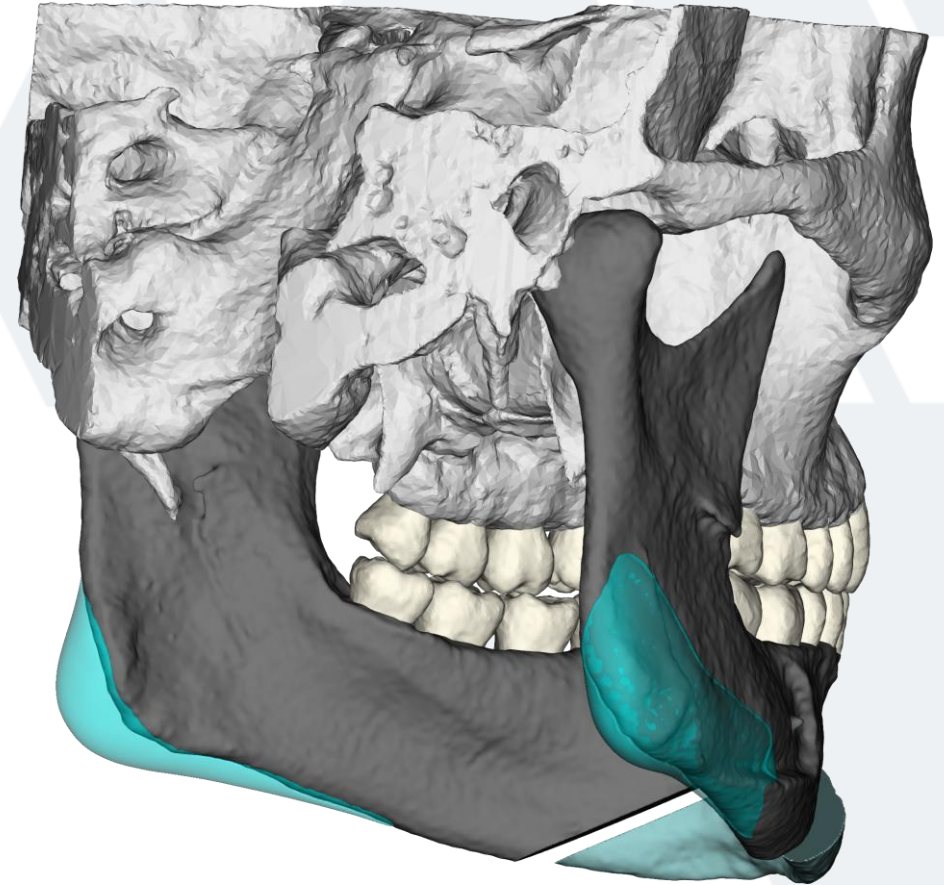

Planning

Gozzi Alberto: 25AA01

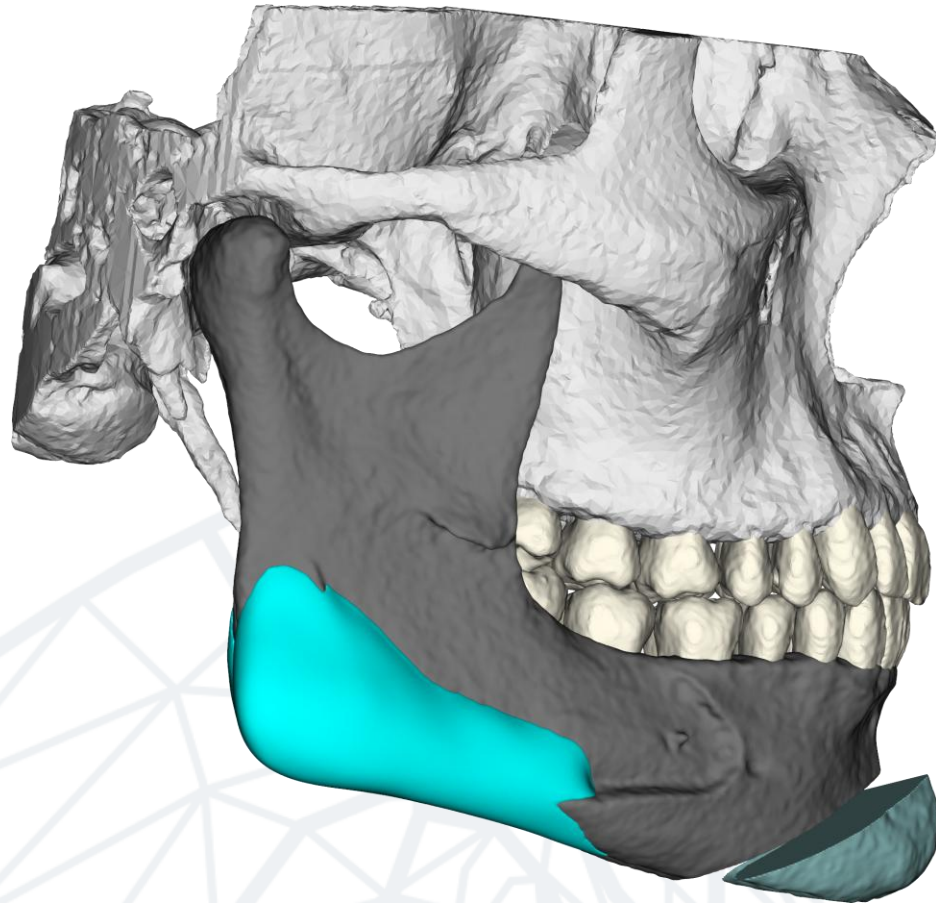

6,0 mm



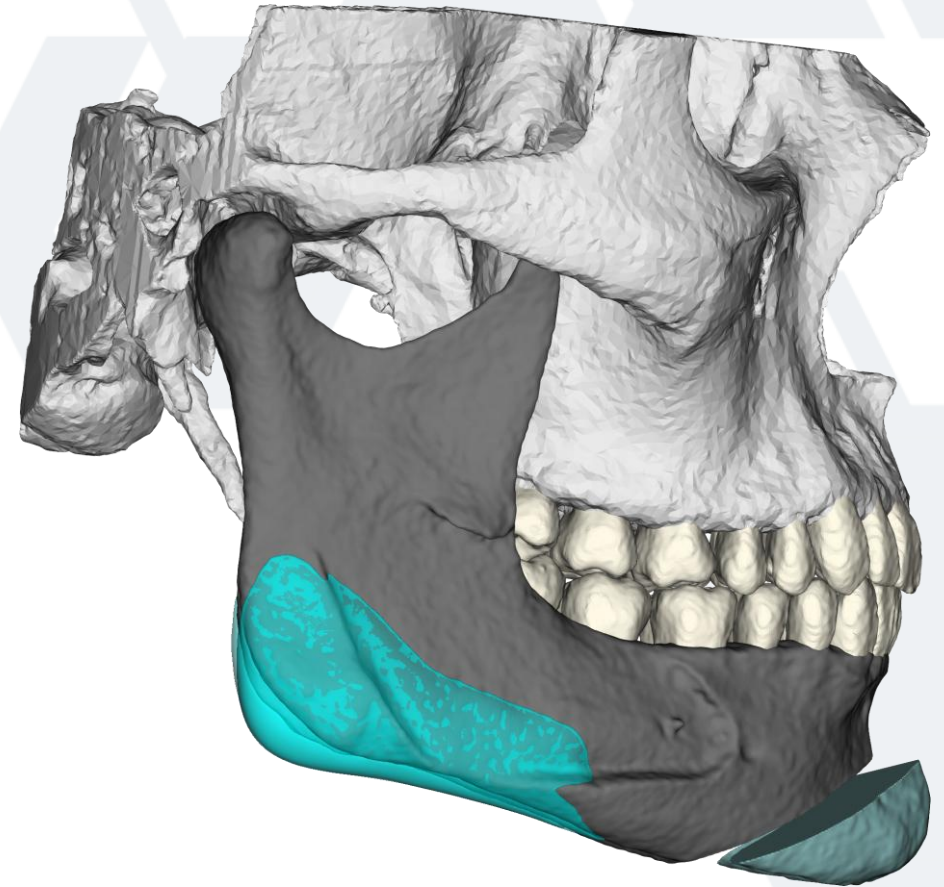

Planning

Gozzi Alberto: 25AA01



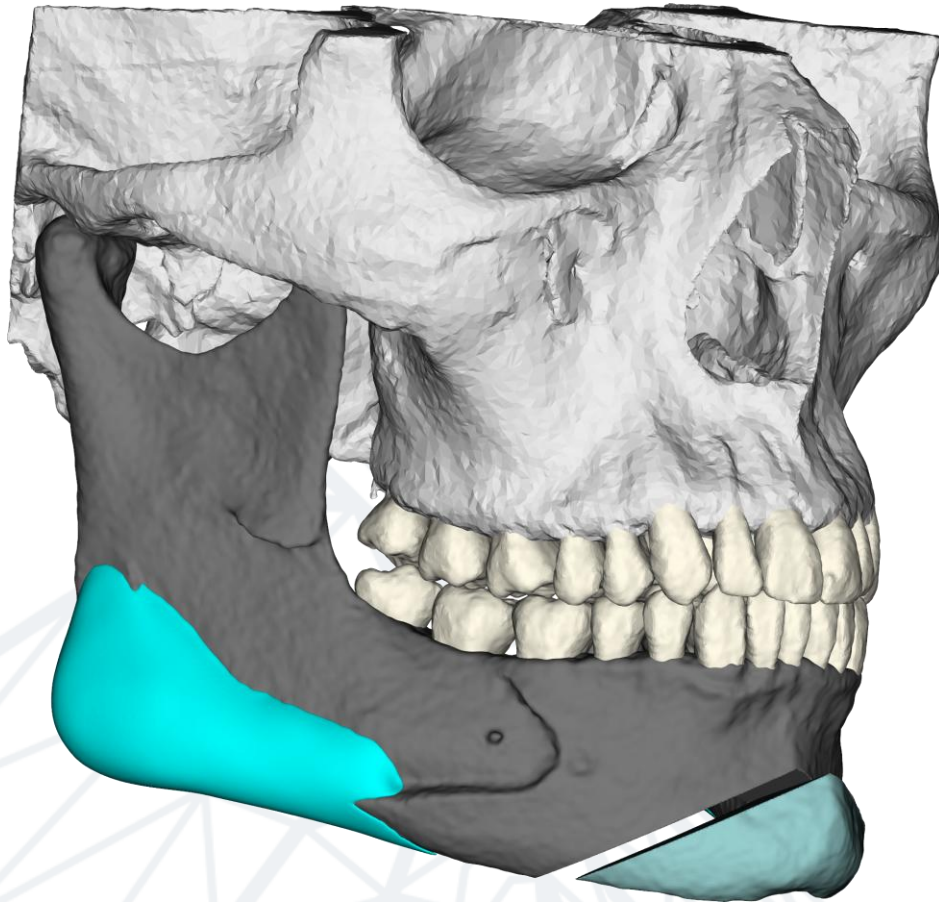

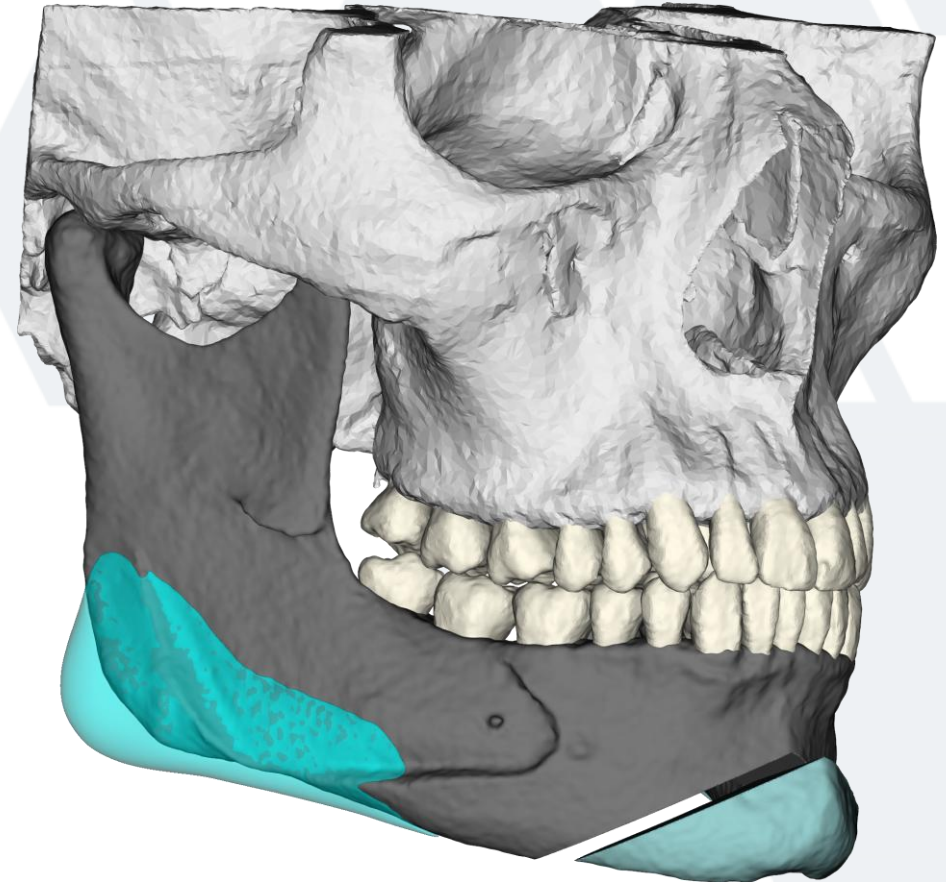

Planning

Gozzi Alberto: 25AA01



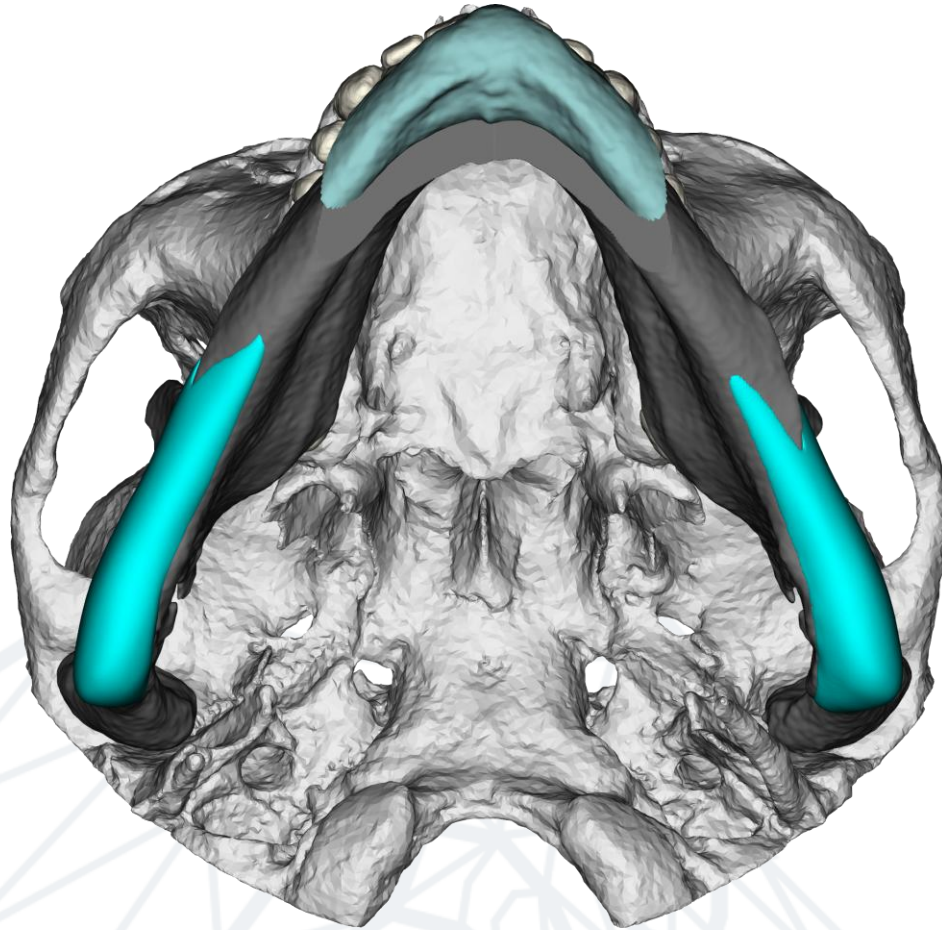

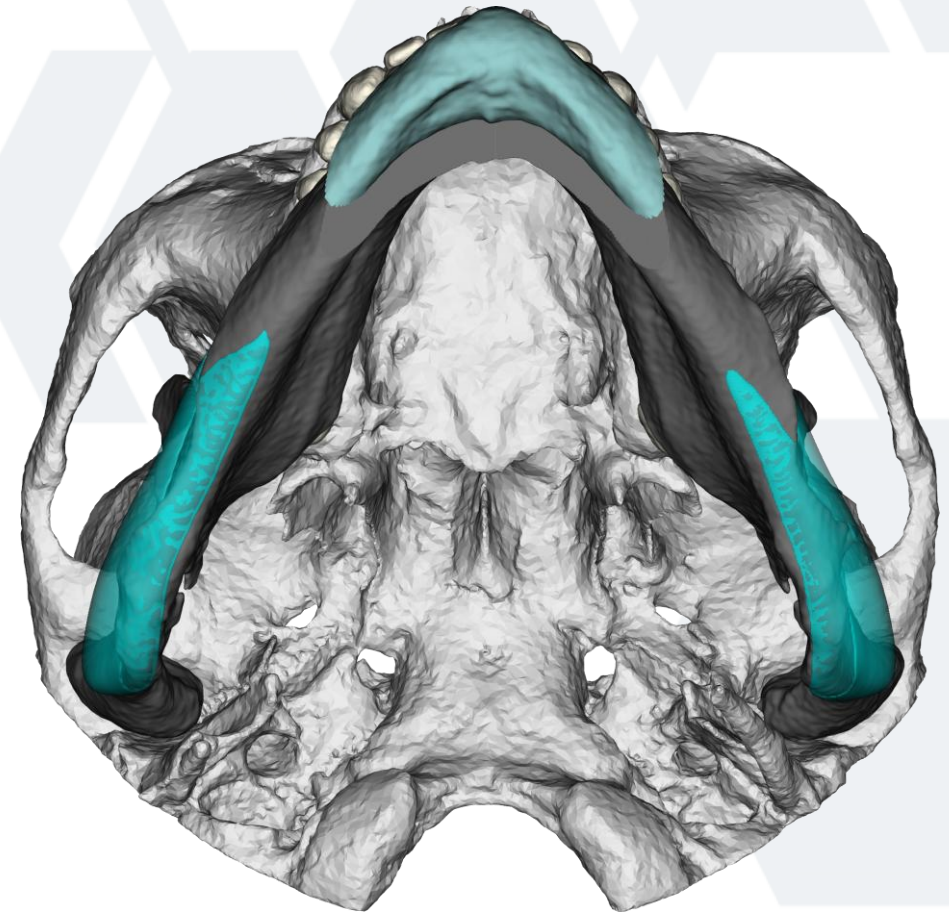

Planning VS Pre

Gozzi Alberto: 25AA01



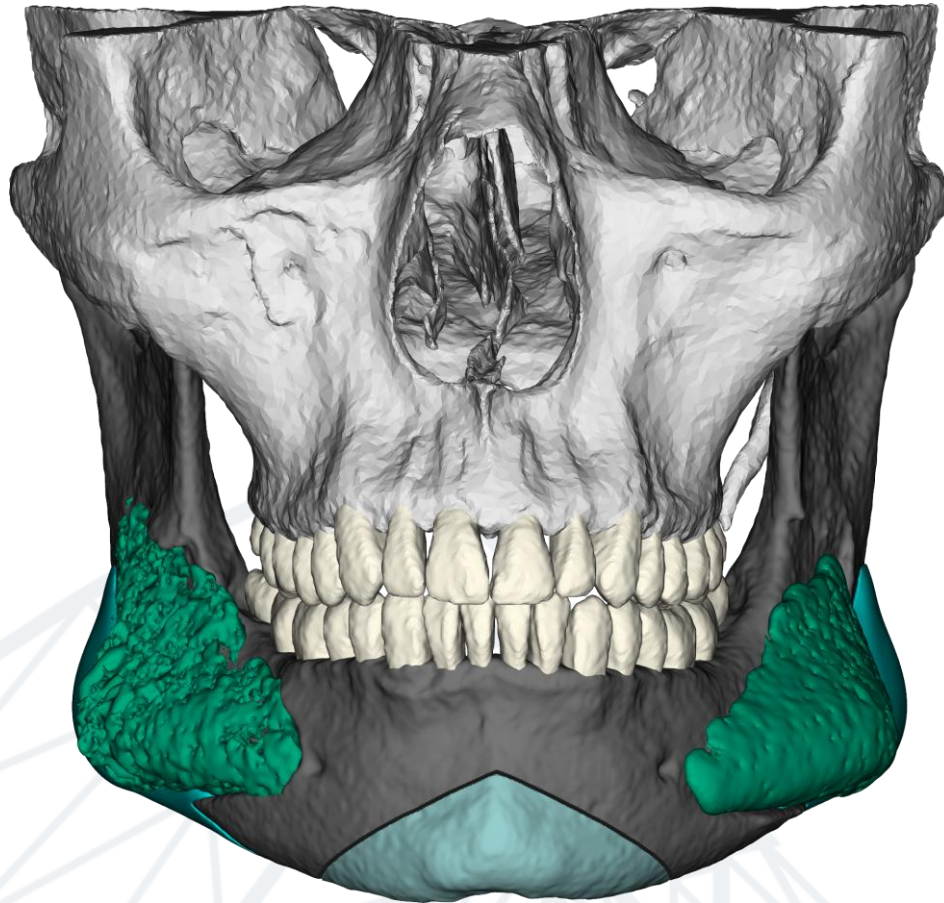

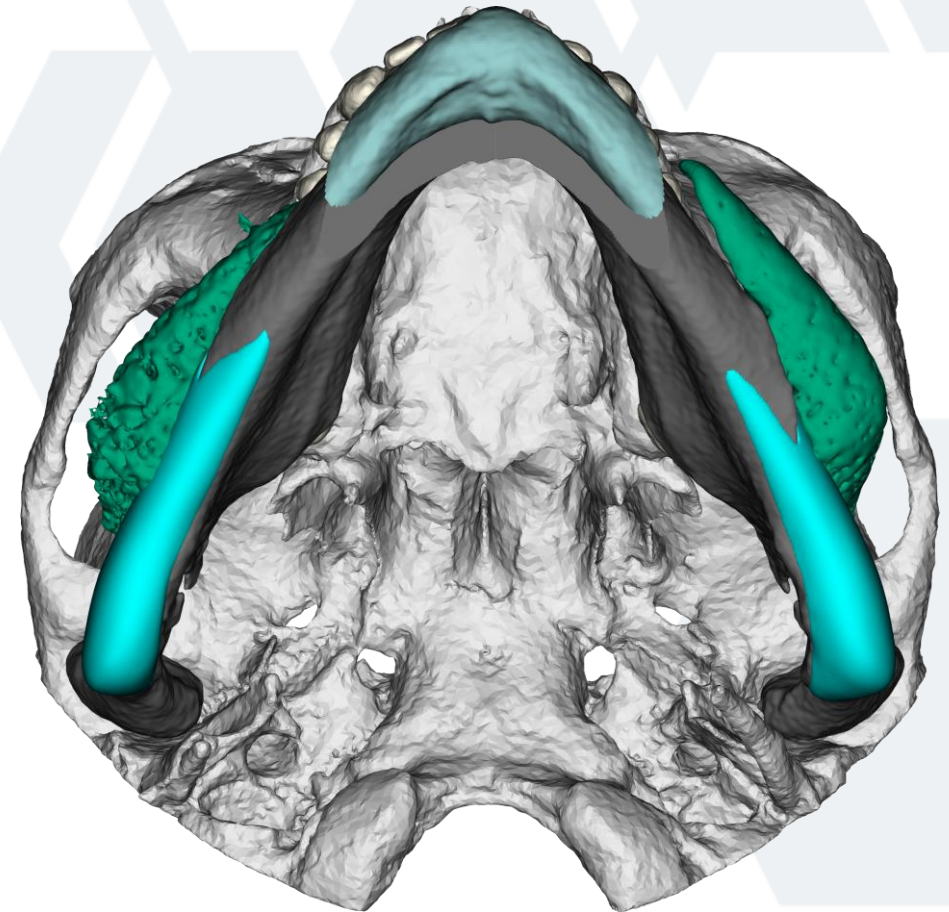

Planning VS Pre

Gozzi Alberto: 25AA01

